a

Phrase Grounding

Ground-Truth Prediction



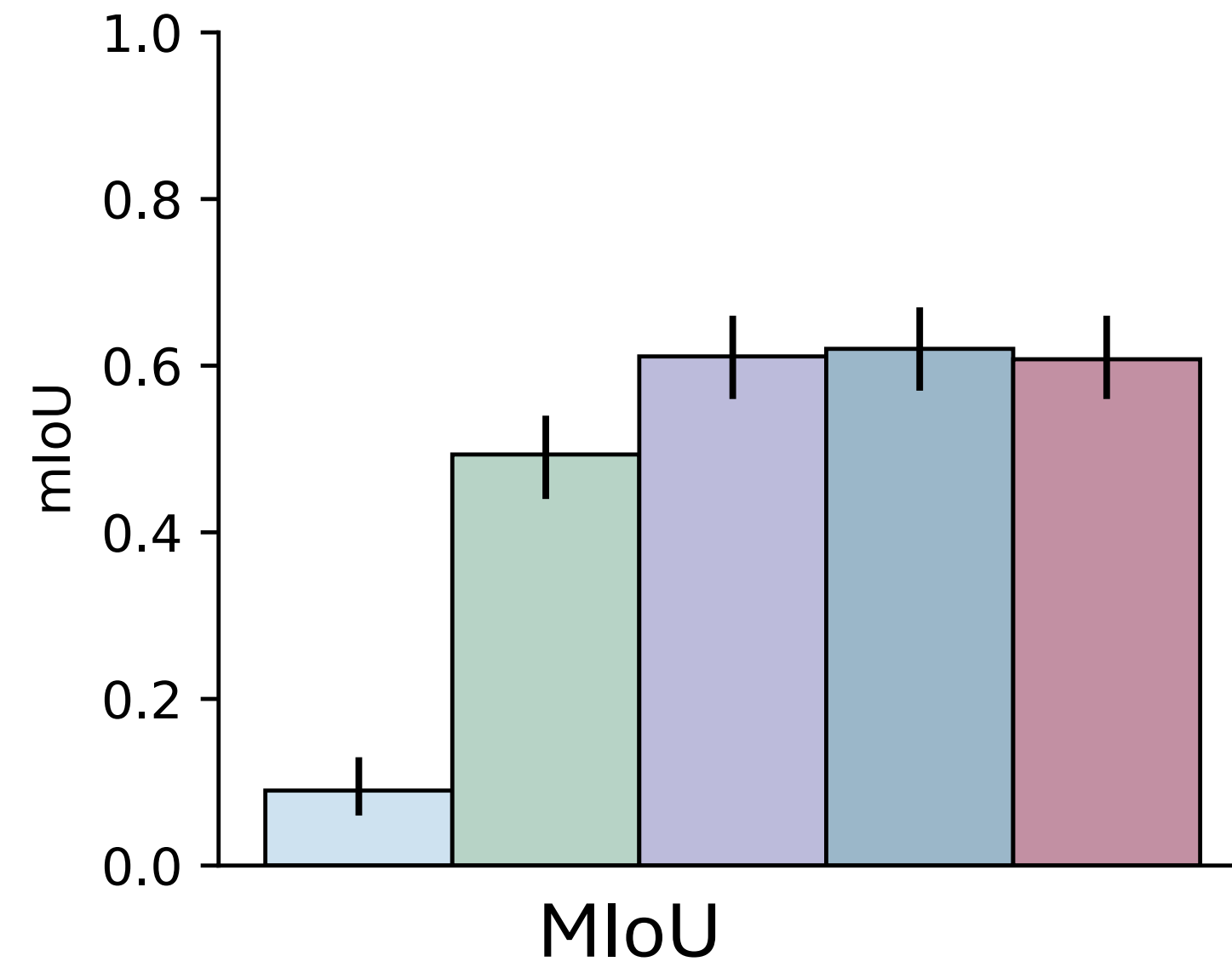

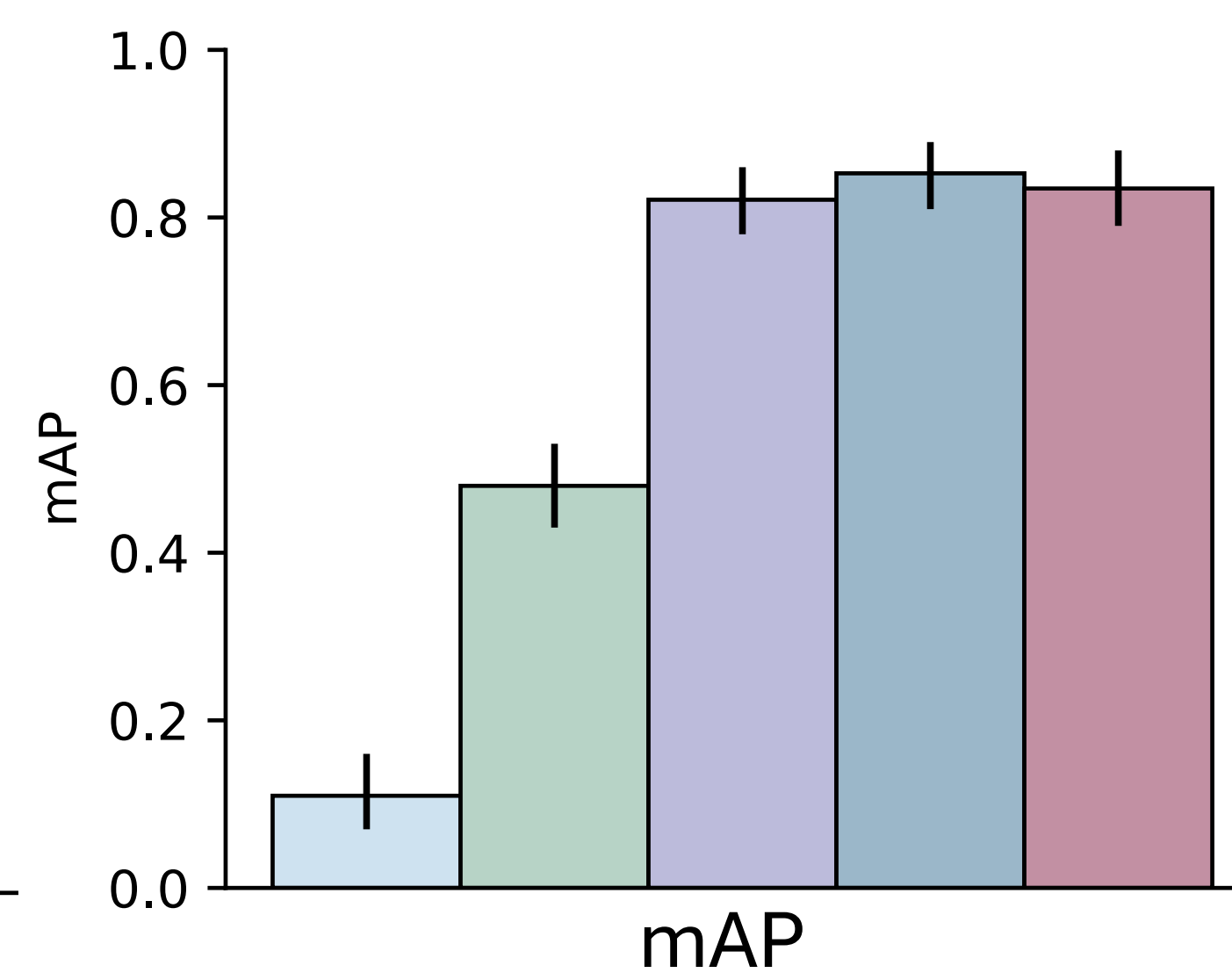

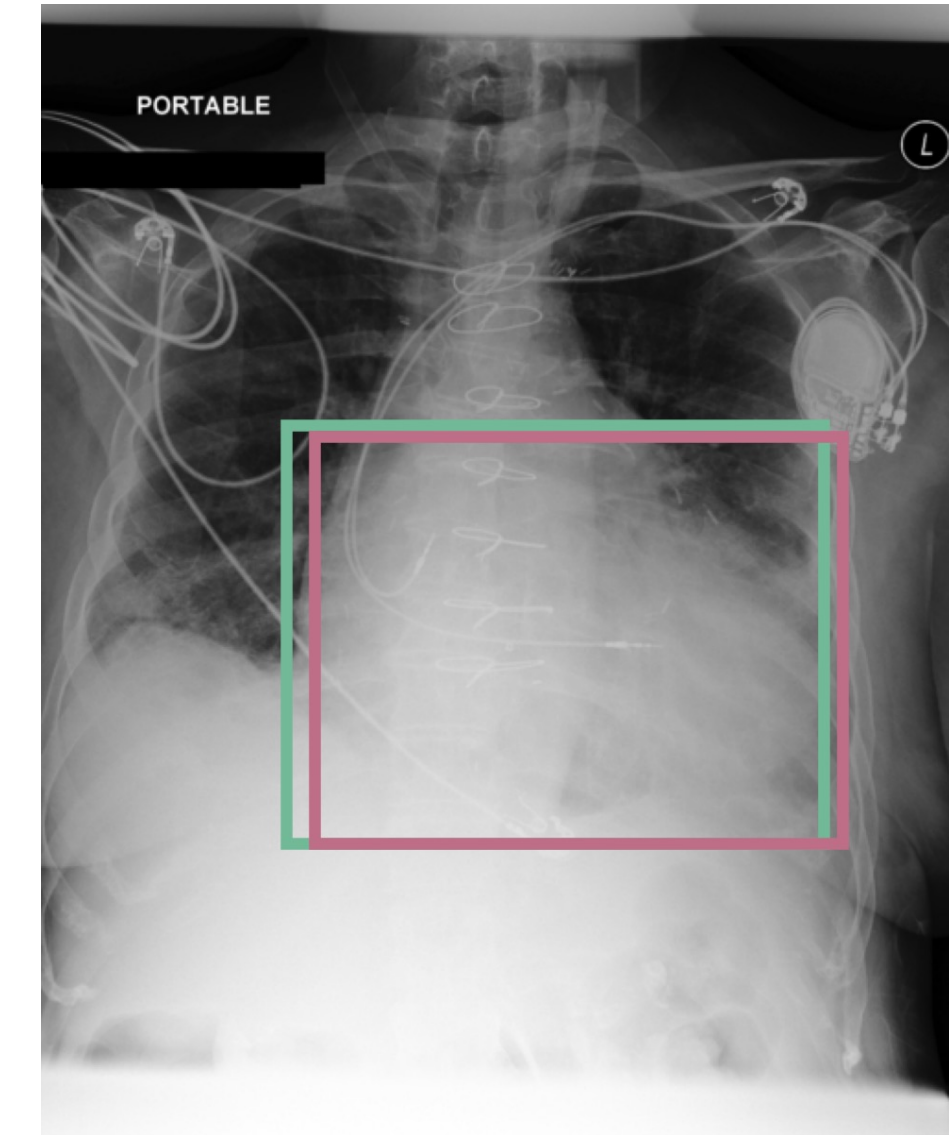

Moderate cardiomegaly is present



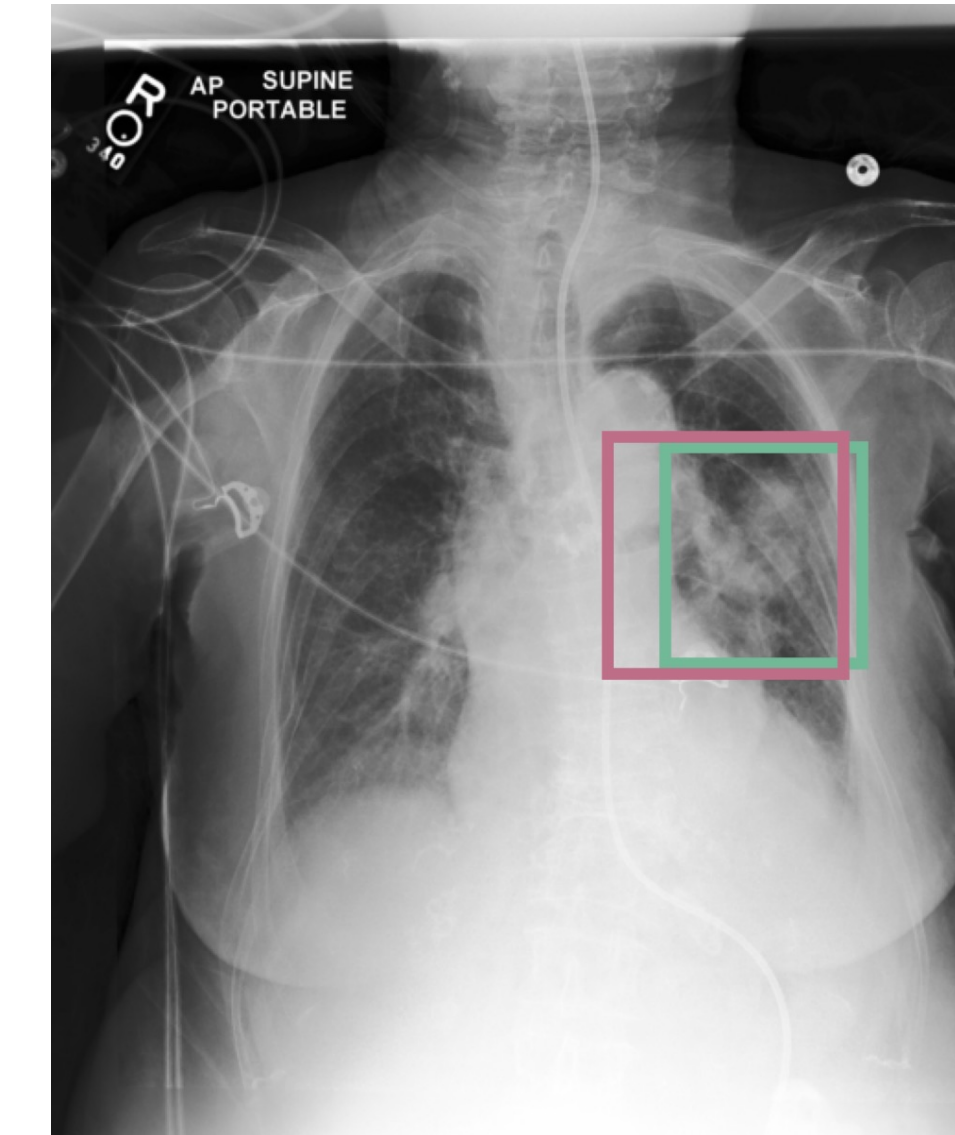

Patchy consolidation in the mid left lung

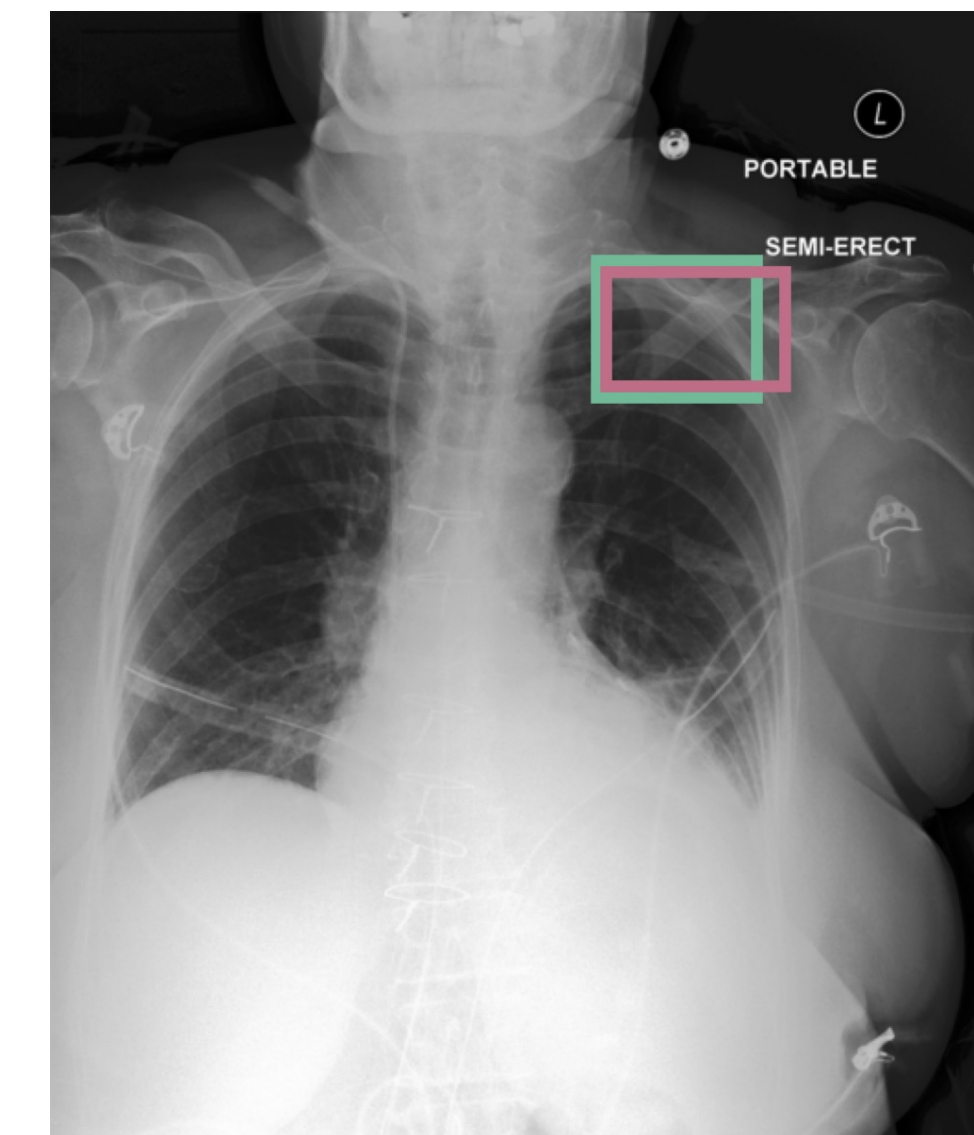

A very small left apical pneumothorax is present

b

Abnormality Grounding

Ground-Truth Prediction



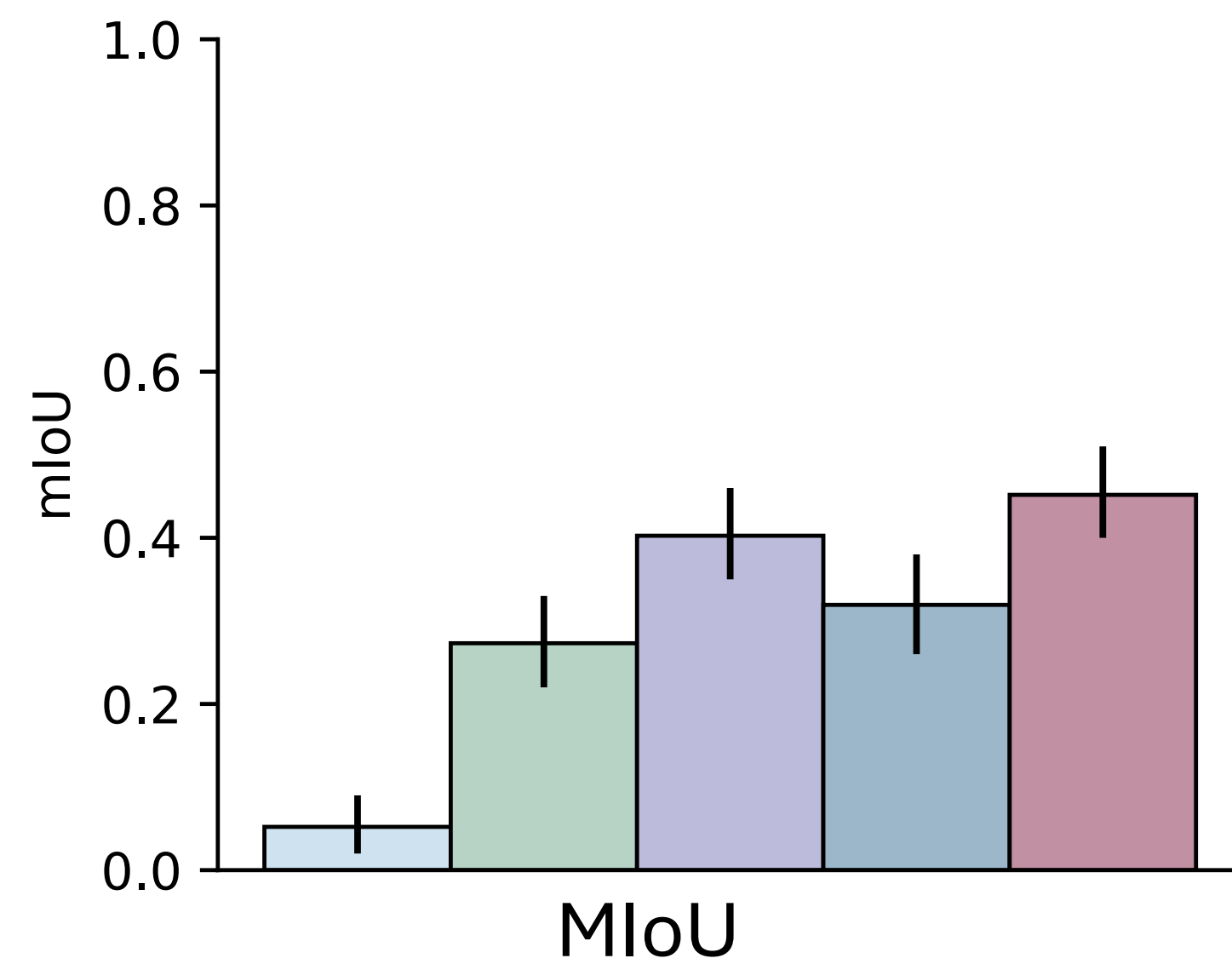

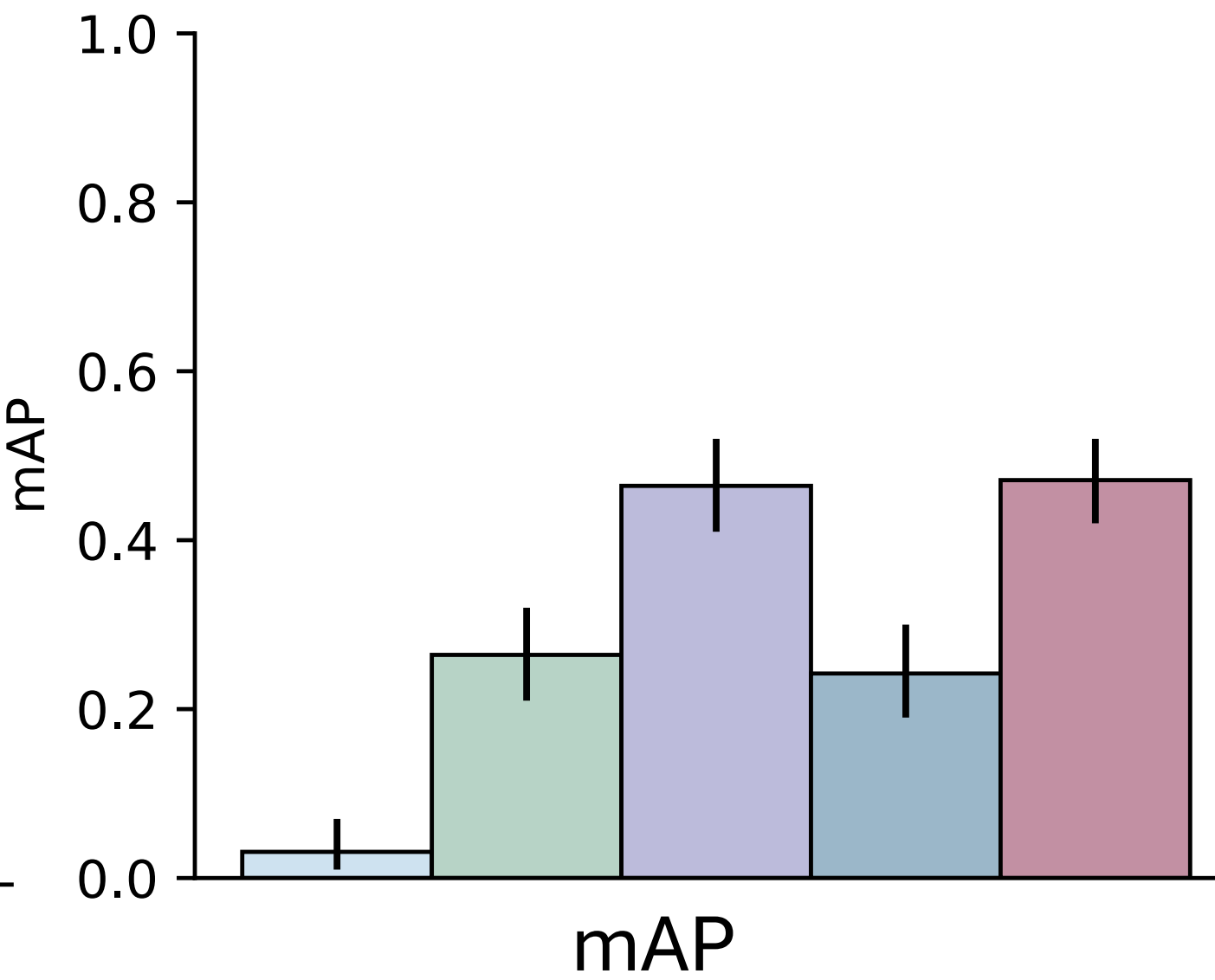

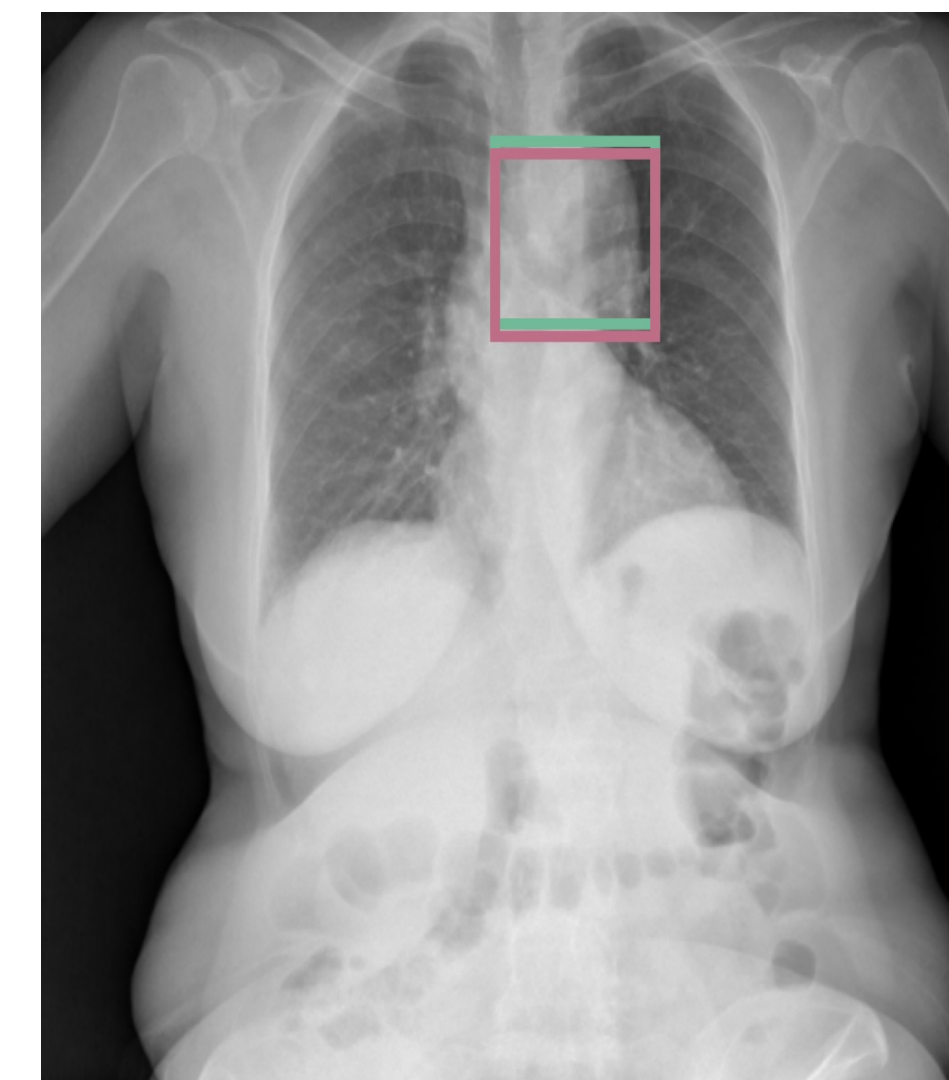

Aortic enlargement



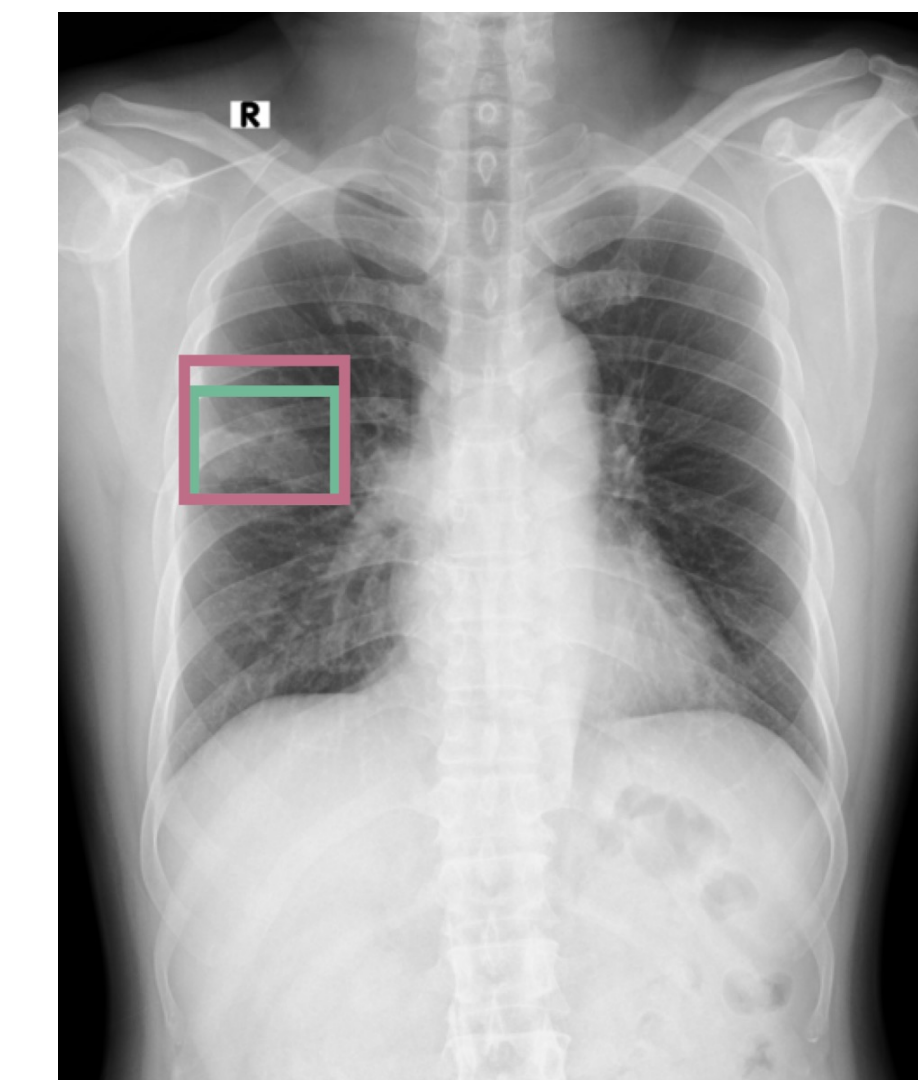

Lung opacity



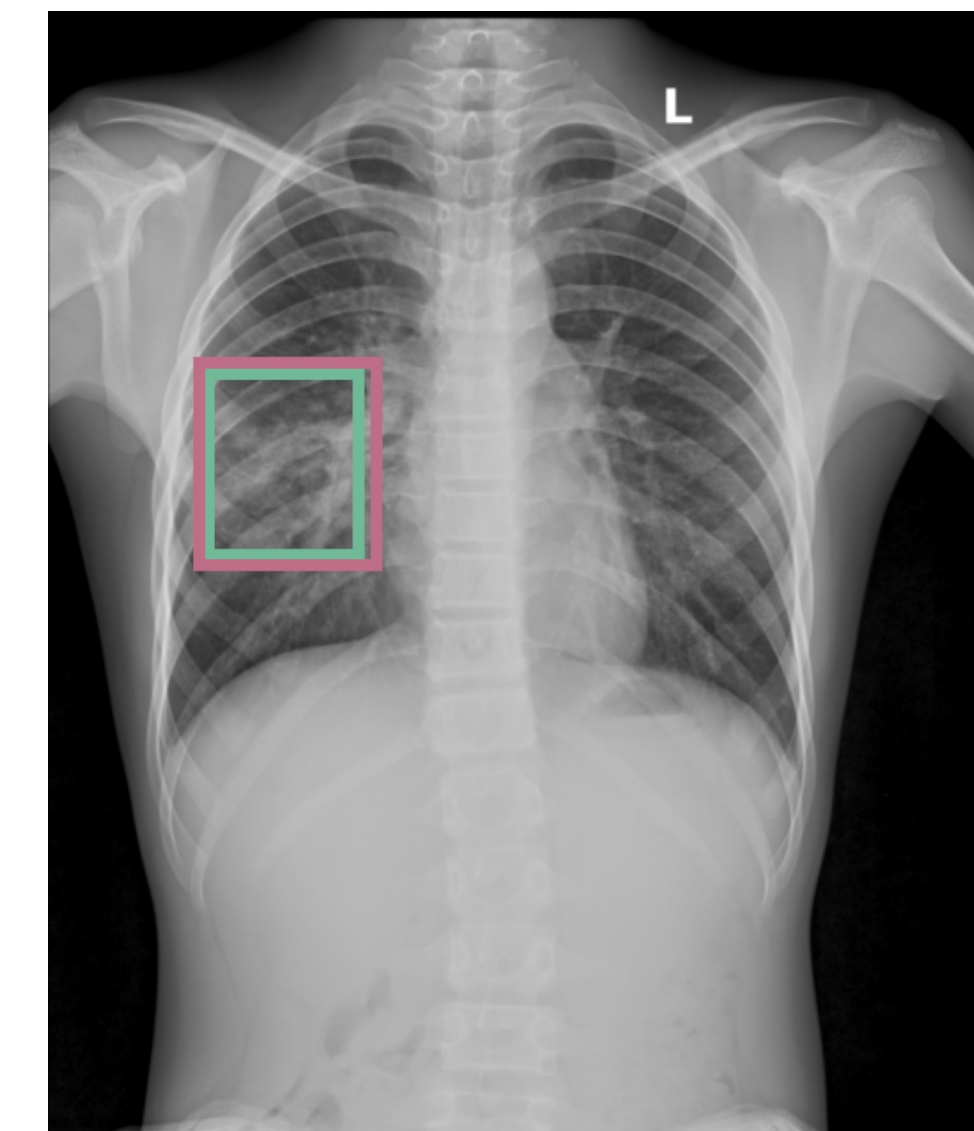

Infiltration